# (877) 727-6800 www.antechimagingservices.com

\*For best printing results please use Chrome or IE. Owner's Copy

# PennHIP Report

Referring Veterinarian: Dr Jamie Mulcahy Clinic Name: Greencross Vets Mudgeeraba	
Email: greencross.mudgeeraba@greencrossvet.co <b>filiaic</b> Address: 2 Worongary Road Rd	
Mudgeeraba, QLD 4213	
Phone: 6 (175) 530-5555	
Fax:6 (175) 530-5668	

## Patient Information

Client: Simmons, Carla & David	Tattoo Num:
Patient Name: Tallai Bella Mia	Patient ID: 22586356
Reg. Name:	Registration Num:
PennHIP Num: 157064	Microchip Num: 953010004989658
Species: Canine	Breed: LABRADOODLE
Date of Birth: 08 Jan 2021	Age: 17 weeks
Sex: Female	Weight: 15.7 lbs/7.1 kgs
Date of Study: 11 May 2021	Date Submitted: 19 May 2021
Date of Report: 20 May 2021	

# Findings

Distraction Index (DI): Right DI = 0.38, Left DI = 0.37. Osteoarthritis (OA): No radiographic evidence of OA for either hip. Cavitation/Other Findings: No cavitation present.

### Interpretation

Distraction Index (DI): The laxity ranking is based on the hip with the greater laxity (larger DI). In this case the DI used is 0.38.

OA Risk Category: The DI is between 0.31 and 0.49. This patient is at mild risk for hip OA. Distraction Index Chart:



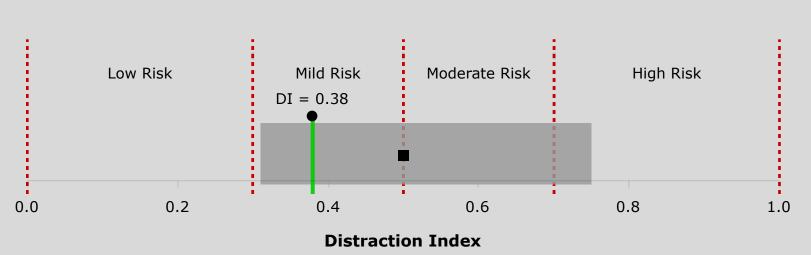

### LABRADOODLE

**BREED STATISTICS:** This interpretation is based on a cross-section of 9047 canine patients of the LABRADOODLE breed in the AIS PennHIP database. The gray strip represents the central 90% range of DIs (0.31 - 0.75) for the breed. The breed average DI is 0.50 (solid square). The patient DI is the solid circle (0.38).

**SUMMARY:** The degree of laxity (DI = 0.38) falls within the central 90% range of DIs for the breed. This amount of hip laxity places the hip at a mild risk to develop hip OA. No radiographic evidence of OA for either hip.